Journal of Advances in Medicine and Medical Research



25(9): 1-5, 2018; Article no.JAMMR.40153 ISSN: 2456-8899 (Past name: British Journal of Medicine and Medical Research, Past ISSN: 2231-0614, NLM ID: 101570965)

The Retinal Layers in the Preservation of Visual Acuity in the Early Stages of Idiopathic Intracranial Hypertension

Reşat Duman^{1*}, Güliz Fatma Yavaş², Esma Norman³, Sibel İnan¹ and Rahmi Duman¹

¹Department of Ophthalmology, School of Medicine, Afyon Kocatepe University, Afyonkarahisar, Turkey.

²Department of Ophthalmology, School of Medicine, Hacettepe University, Ankara, Turkey. ³Department of Ophthalmology, Kütahya Gediz State Hospital, Kütahya, Turkey.

Authors' contributions

This work was carried out in collaboration between all authors. Authors Reşat Duman and GFY designed the study. Author EN performed the statistical analysis. Authors Reşat Duman and Rahmi Duman wrote the protocol and wrote the first draft of the manuscript. Authors Reşat Duman and Sİ managed the analyses of the study. Author Reşat Duman managed the literature searches. All authors read and approved the final manuscript.

Article Information

DOI: 10.9734/JAMMR/2018/40153 <u>Editor(s):</u> (1) Thiago Goncalves dos Santos Martins, Department of Ophthalmology, Federal University of Sao Paulo, Brazil. (2) Barbara Giambene, Department of Translational Surgery and Medicine, University of Firenze, Italy. (3) Kotini Athanasia, Professor, Lab. of Medical Physics, Medical School, Democritus University of Thrace, Alexandroupoli, Greece. <u>Reviewers:</u> (1) Ani Efeoghene Uchenna, Nigeria. (2) Muhammed Şahin, Dicle University, Turkey. Complete Peer review History: http://www.sciencedomain.org/review-history/23728

> Received 8th January 2018 Accepted 14th March 2018 Published 20th March 2018

Original Research Article

ABSTRACT

Purpose: To investigate the thickness of the retinal layers in the preservation of visual acuity in the early stages of the disease in patients with papilledema associated with idiopathic intracranial hypertension (IIH).

Study Design: Retrospective clinical study.

Methods: Right eyes of 23 IIH patients and 28 healthy control subjects were included in the study. Peripapillary retinal nerve fiber layer (RNFL) thickness in four quadrants and average ganglion cell layer (GCL) thickness measured by high-definition optical coherence tomography (at a presentation in both groups, and also at 6-months after the presentation in the patient group) were retrospectively analysed.

Results: Mean age was 38.9 ± 11.9 years in the patients and 42.8 ± 10.2 years in the control subjects (p=0.19). All of the participants were female. Mean RNFL in all quadrants was significantly higher in the patients compared to controls. Mean RNFL in all quadrants was considerably lower at 6-months of presentation compared to that at presentation (p<0.005), whereas mean GCL was similar in both groups.

Conclusion: No changes were observed in the GCL of IIH patients in the early stage, despite significant RNFL changes. This may explain the preservation of visual acuity in the early stages of the disease.

Keywords: Pseudotumor cerebri; ganglion cell complex; nerve fiber layer; papilledema.

1. INTRODUCTION

Idiopathic intracranial hypertension (IIH), also known as pseudotumor cerebri, is a condition of increased intracranial pressure, headache and visual disturbances without a space-occupying lesion. Obesity and female gender are the most common risk factors for IIH [1,2]. Visual symptoms of patients with IIH include blurred vision, temporary loss of vision or visual field loss [2]. Loss of vision in IIH is usually insidious, and visual acuity is affected in later stages. The aetiology is not precisely known, however, some cases associated with anaemia, corticosteroid therapy, and antibiotic use have been reported [3-6].

Neuroimaging is quite essential in the diagnosis and follow-up of IIH. However, neuroimaging is inadequate to monitor the morphologic and functional characteristics of the optical disc. One of the imaging modalities used in the diagnosis and follow-up of papilledema in IIH is Optical coherence tomography (OCT). OCT is an easy, quick and non-invasive technique to obtain in vivo cross-sectional images of the macula and optic nerve head, and it can be used in the diagnosis and follow-up of both newly diagnosed and chronic IIH cases [7].

This study aimed to investigate the thickness of the retinal layers in the preservation of visual acuity in the early stages of the disease in patients with papilledema associated with idiopathic intracranial hypertension (IIH).

2. MATERIALS AND METHODS

This retrospective study followed the ethical standards of the Declaration of Helsinki and was approved by the institutional review board. Afyon Kocatepe University clinical research ethics committee waived the requirement for informed consent for this retrospective study. Right eyes of 23 IIH patients (who met the modified Dandy diagnostic criteria) and 28 healthy control subjects matched for age and gender. were included in the study. Acetazolamide was used to treat all IIH patients The best-corrected visual acuity routinely. (BCVA) was measured with Snellen and converted to a logMar for statistical analysis. Peripapillary retinal nerve fiber layer (RNFL) thickness in four quadrants and average ganglion cell layer (GCL) thickness measured by highdefinition OCT (Spectral Domain, Carl Zeiss Meditec) (at the presentation in both groups, and also at 6-months after a presentation in the patient group) were retrospectively analysed. The GCL analysis was performed through dilated pupil with a software of the ganglion cell analysis (GCA) algorithm. Also, peripapillary retinal nerve fiber layer (RNFL) thickness measurements were made using the 200 × 200 optical disc cube Cirrus HD-OCT software in four quadrants (Fig. 1).

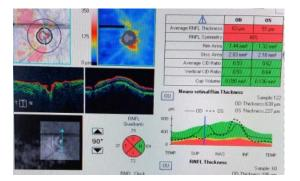

Fig. 1. The OCT image (Peripapillary retinal nerve fiber layer (RNFL) thickness in four quadrants

Differences between patients and control subjects and follow-up differences in patients were evaluated using Wilcoxon test and Mann-Whitney U test.

3. RESULTS

Mean age was 38.9 ± 11.9 years in the patients and 42.8 ± 10.2 years in the control subjects (p = 0.19). The mean converted BCVA was 0.0 in healthy control subjects. The mean BCVA at presentation was 0.3 ± 0.1 at the presentation and at 6-months after presentation 0.2 ± 0.1 in IIH patients.

All of the participants were female. Mean GCL thickness at presentation was $80.1 \pm 13.3 \mu m$ in the patients and $81.7 \pm 13.5 \mu m$ in the control subjects (p = 0.88). Mean GCL thickness at 6-months after presentation was $81.1 \pm 11.4 \mu m$ in the patients (p = 0.85) (Table 1).

Mean RNFL thickness in all quadrants was significantly higher in the patients at the presentation compared to control subjects [in superior quadrant: $138.2 \pm 40.9 \ \mu m \ vs. 120.0 \pm 16.1 \ \mu m \ (p = 0.046)$, in temporal quadrant: $91.9 \pm 64.9 \ \mu m \ vs. 66.5 \pm 9.3 \ \mu m \ (p = 0.037)$, in inferior quadrant: $172.3 \pm 65.4 \ \mu m \ vs. 126.7 \pm 15.9 \ \mu m \ (p = 0.005)$, in nasal quadrant: $96.7 \pm 39.2 \ \mu m \ vs. 75.0 \pm 12.5 \ \mu m \ (p = 0.010)$] (Table 2).

Mean RNFL thickness in all quadrants was significantly lower at 6-months after presentation compared to that at presentation (p <0.005)

(Table 3), whereas mean GCL thickness was similar in both groups.

4. DISCUSSION

The primary goal of treatment in patients with IIH is to prevent irreversible damage to the optic disc. In this regard, optical disc imaging methods are quite significant. However, there is still controversy about the role of RNFL thickness as a diagnostic and follow up tool in the IIH. Huang-Link et al. and Kaufhold et al. showed that RNFL thickness did not differ between IIH patients and healthy controls [7,8].

However in contrast to their findings, Skau et al. and Rebolleda et al. reported higher RNFL thickness in all four quadrants in newly diagnosed IIH patients compared with controls [9,10]. Similarly, in the present study, we observed significantly higher RNFL thickness in the newly diagnosed IIH patients compared to control subjects.

Furthermore, Rebolleda et al. and Yri HM et al. also showed that the mean RNFL thickness declined rapidly after treatment [10-11], which is in consistence with our follow-up findings. According to our findings, we suggest that RNFL thickness measured by OCT can be used as a sensitive tool in the diagnosis and follow-up of papilledema in patients with IIH.

Table 1. Co	mparison of GCL	thickness between	IIH patients and	l control subjects
-------------	-----------------	-------------------	------------------	--------------------

	IIH	Control	p value
Mean GCL thickness at the presentation µm	80.1 ± 13.3	81.7 ± 13.5	0.88
Mean GCL thickness at 6-months after presentation µm	81.1 ± 11.4	81.7 ± 13.5	0.85
µm: micrometre			

 Table 2. Comparison of mean RNFL thickness between IIH patients (at the presentation) and control subjects

	IIH	Control	p value
Superior RNFL µm	138.2 ± 40.9	120.0 ± 16.1	0.046
Temporal RNFL µm	91.9 ± 64.9	66.5 ± 9.3	0.037
Inferior RNFL µm	172.3 ± 65.4	126.7±15.9	0.005
Nasal RNFL µm	96.7 ± 39.2	75.0 ± 12.5	0.010

µm: micrometre

Table 3. Comparison between mean RNFL thickness at the presentation and at 6-months after presentation in IIH patients

	At the presentation	At 6-months after presentation	p value
Superior RNFL µm	138.2 ± 40.9	114.5 ± 20.6	0.005
Temporal RNFL µm	91.9 ± 64.9	68.6 ± 10.5	0.005
Inferior RNFL µm	172.3 ± 65.4	134.3 ± 25.1	0.008
Nasal RNFL µm	96.7 ± 39.2	76.4 ± 19.7	0.001

µm: micrometre

However, as RNFL thickness can be affected by various other diseases such as retinal vein occlusion, anterior ischemic optic neuropathy and severe hypertensive retinopathy, it may be not specific enough to monitor IIH process [8,11-14]. So, evaluating it together with other parameters such as GCL may be needed. GCL thickness is an important parameter to evaluate optic atrophy in some optic neuropathies (glaucoma-associated, compressive or demyelinating) [15-17]. And previously, it has been shown that GCL thickness correlates with visual function better than RNFL thickness [18]. There is limited controversial literature data on the role of GCL thickness in the diagnosis and follow-up patients with IIH. Previously, Marzoli et al. suggested that GCL thickness was a more reliable estimate of early optic atrophy in patients with IIH, even in cases without papilledema or visual loss [19]. However, Huang-Link et al. did not show significant changes in GCL in IIH patients compared to healthy controls. And they suggested that GCL thickness was not affected by optic nerve head swelling, even in severe papilledema [7]. Moreover, in the study of the NORDIC Idiopathic Intracranial Hypertension Study Group, minor GCL thinning was observed at 3 and 6 months compared to baseline (p = 0.06) [20]. Similarly, we observed no significant changes in the GCL in IIH patients in the early stage, despite significant RNFL changes. This finding may explain the preservation of visual acuity in the early stages of the disease.

In IIH patients, visual damage is insidiously advancing and the central visual acuity is preserved until late stages. In some previous studies, the overall thinning of the macula in resolving papilledema was reported [21,22]. Brian E. et al reported significant thinning of the GCL and inner plexiform layer in patients with papilledema compared to controls. and suggested that thinner nuclear layers in the macula might be a reliable method to quantify subclinical atrophy in eyes with resolving papilledema [23]. Thus, performing OCT in patients with IIH is gradually becoming more important to measure and follow-up subclinical atrophy.

5. CONCLUSION

In conclusion, in newly diagnosed IIH patients, significant RNFL changes are observed despite preserved visual acuities and regular GCL. OCT, especially measurement of RNFL thickness, can be used as a quick and non-invasive imaging

Duman et al.; JAMMR, 25(9): 1-5, 2018; Article no.JAMMR.40153

technique in diagnosis and follow-up of IIH patients. However more specific tests for IIH are still needed.

CONSENT

Afyon Kocatepe University clinical research ethics committee waived the requirement for informed consent for this retrospective study.

ETHICAL APPROVAL

As per international standard or university standard written ethical permission has been collected and preserved by the authors.

COMPETING INTERESTS

Authors have declared that no competing interests exist.

REFERENCES

- 1. Friedman DI. Idiopathic intracranial hypertension. Curr Pain Headache Rep. 2007;11:62–68.
- 2. Liu IH, Wang AG, Yen MY. Idiopathic intracranial hypertension: Clinical features in Chinese patients. Jpn J Ophthalmol. 2011;55:138-42.
- 3. Binder DK, Horton JC, Lawton MT, McDermott MW. Idiopathic intracranial hypertension. Neurosurgery. 2004;54:538– 551.
- Weese-Mayer DE, Yang RJ, Mayer JR, Zaparackas Z. Minocycline and pseudotumor cerebri: The well-known but wellkept secret. Pediatrics. 2001;108:519– 520.
- 5. Newton M, Cooper BT. Benign intracranial hypertension during prednisolone treatment for inflammatory bowel disease. Gut. 1994;35:423–425.
- Jeng MR, Rieman M, Bhakta M, Helton K, Wang WC Pseudotumor cerebri in two adolescents with acquired aplastic anemia. J Pediatr Hematol Oncol. 2002;24:765– 768.
- Huang-Link 7. YM, Al-Hawasi Α, YP. Jin OCT Oberwahrenbrock T, measurements of optic nerve head changes idiopathic intracranial in hypertension. Clin Neurol Neurosurg. 2015;130:122-7.
- 8. Kaufhold F, Kadas EM, Schmidt C, Kunte H, Hoffmann J, Zimmer-mann H, et al. Optic nerve head quantification in

idiopathic intracranial hypertension by spectral domain. PLoS One. 2012;7: e36965.

- 9- Skau M, Yri H, Sander B, Gerds TA, Milea D, Jensen R Diagnostic value of optical coherence tomography for intracranial pressure in idiopathic intracranial hypertension. Graefes Arch Clin Exp Ophthalmol. 2013;251:567-74.
- Rebolleda G, Muñoz-Negrete FJ.Follow-up of mild papilledema in idiopathic intracranial hypertension with optical coherence tomography. Invest Ophthalmol Vis Sci. 2009;50:5197-200.
- Yri HM, Wegener M, Sander B, Jensen R. Idiopathic intracranial hypertension isnot benign: A long-term outcome study. J Neurol. 2012;259:886–94.
- 12. Karam EZ, Hedges TR. Optical coherence tomography of the retinal nerve fibre layer in mild papilloedema and pseudopapilloedema. Br J Ophthalmol. 2005;89:294–298
- Tsai JC, Lin PW, Teng MC, Lai IC Longitudinal changes in retinal nerve fiber layer thickness after acute primary angle closure measured with optical coherence tomography. Investig Ophthalmol Vis Sci. 2007;48:1659–1664
- Marzoli SB, Ciasca P, Curone M, Cammarata G, Melzi L, Criscuoli A, et al. Quantitative analysis of optic nerve damage in idiopathic intracranial hypertension(IIH) at diagnosis. Neurol Sci. 2013;34:143–5.
- Sung KR,Wollstein G, Kim NR, Na JH, Nevins JE, Kim CY, et al. Macular assessment using optical coherence tomography for glaucoma diagnosis. Br J Ophthalmol. 2012;96:1452–1455.
- Monteiro ML, Costa-Cunha LV, Cunha LP, Malta RF. Correlation between macular and retinal nerve fibre layer Fourierdomain OCT measurements and visual field loss in chiasmal compression. Eye (Lond). 2010;24:1382–1390.

- Monteiro ML, Fernandes DB, Apostolos-Pereira SL, Callegaro D. Quantification of retinal neural loss in patients with neuromyelitis optica and multiple sclerosis with or without optic neuritis using Fourierdomain optical coherence tomography. Invest Ophthalmol Vis Sci. 2012;53:3959– 3966.
- Saidha S, Syc SB, Ibrahim MA, et al. Primary retinal pathology in multiple sclerosis as detected by optical coherence tomography. Brain. 2011;134:518–33.
- Marzoli SB, Ciasca P, Curone M, Cammarata G, Melzi L, Criscuoli A, Bussone G, D'Amico D. Quantitative analysis of optic nerve damage in idiopathic intracranial hypertension (IIH) at diagnosis. Neurol Sci. 2013;34:143-5.
- 20. Optical Coherence Tomography Substudy Committee and the NORDIC Idiopathic Intracranial Hypertension Study Group. Papilledema Outcomes from the Optical Coherence Tomography Substudy of the Idiopathic Intracranial Hypertension Treatment Trial. Ophthalmology. 2015;122: 1939-1945.
- Afonso CL. 21. Monteiro ML. Macular thickness measurements with frequency domain- OCT for quantification of axonal loss in chronic papilledema from pseudotumor cerebri syndrome. Eve (Lond). 2014;28:390-398.
- El-Dairi M, Freedman SF, Asrani S, Buckley E, Bhatti MT. Optical coherence tomography in mildly swollen optic nerves due to idiopathic intracranial hypertension. Paper Presented at: Annual Meeting of the American Academy of Ophthalmology, Atlanta, GA. November 9; 2008.
- Brian E. Goldhagen, M. Tariq Bhatti, Pratul P. Srinivasan, Stephanie J. Chiu, Sina Farsiu, Mays A. El-Dairi, Retinal Atrophy in Eyes With Resolved Papilledema Detected by Optical Coherence Tomography J Neuro-Ophthalmol. 2015;35:122-126.

© 2018 Duman et al.; This is an Open Access article distributed under the terms of the Creative Commons Attribution License (http://creativecommons.org/licenses/by/4.0), which permits unrestricted use, distribution, and reproduction in any medium, provided the original work is properly cited.

Peer-review history: The peer review history for this paper can be accessed here: http://www.sciencedomain.org/review-history/23728