

Asian Journal of Case Reports in Surgery

Volume 6, Issue 2, Page 558-561, 2023; Article no.AJCRS.108015

Pilomatrixoma of the Chest Wall: A Case Report

Sagarika Bhole a++* and Sadashiv Bhole a++

^a Department of Surgery, Seven Star Hospital, Nagpur, India.

Authors' contributions

This work was carried out in collaboration between both authors. Both authors read and approved the final manuscript.

Article Information

Open Peer Review History: This journal follows the Advanced Open Peer Review policy. Identity of the Reviewers, Editor(s) and additional Reviewers, peer review comments, different versions of the manuscript, comments of the editors, etc are available here: https://www.sdiarticle5.com/review-history/108015

Case Study

Received: 27/08/2023 Accepted: 01/11/2023 Published: 04/11/2023

ABSTRACT

Pilomatrixoma is typically an isolated benign tumor of the hair follicle matrix with very low incidence, recurrence, and initial diagnostic accuracy. This report presents a case of a on the chest that was initially ignored due to the lack of awareness. The paper helps to emphasize the importance of its vast differential diagnosis.

Keywords: Pilomatricoma; benign tumor; turner's syndrome; dermatology.

1. INTRODUCTION

Pilomatrixoma, pilomatricoma or calcifying epithelioma of Malherbe, is a rare benign tumor characterized by differentiation toward the hair matrix and cells originating in the cortex [1]. About one percent of all benign skin lesions are pilomatrixoma, [2], hence it is a relatively uncommon tumor. From an epidemiological perspective, patients younger than 20 years old, more frequently women, present pilomatrixoma in the existing literature. The majority of tumors were located in the upper body (including head and neck) and the limbs. Pilomatrixoma typically presents as a solitary lesion, although some patients may present multiple lesions [3].

++Resident;

^{*}Corresponding author: E-mail: bhole.sagarika@gmail.com;

Asian J. Case Rep. Surg., vol. 6, no. 2, pp. 558-561, 2023

Pilomatrixoma is a mass that appears under the skin and originates in the deep dermis or subcutaneous tissue. As the top layer of skin thins, sometimes clearly defined arteries or skin ulcerations become visible. Clinically it is presented as a firm, moveable, and slowly Although discomfort or expanding mass. discharge from the lesions is uncommon, it has been reported [4-7]. Due to its diverse clinical pilomatrixoma presentation. is frequently misdiagnosed as epidermal cysts or dermoid prior cysts to surgical removal [7,8], resulting in an extremely low rate of proper preoperative diagnosis. Furthermore, there is a dearth (or paucity) of information about pilomatrixoma occurring in other parts of the body. Thus, we show a case of chest wall pilomatrixoma.

2. CASE PRESENTATION

A 43-year-old male came to general surgery OPD of a tertiary care hospital with the main complaint of "Swelling over chest in the midline since 2 years". The "swelling" was initially of size of a pea which has progressed to the present size of a lemon and was not associated with pain, discharge or fever.

2.1 Clinical Findings

Clinically, a 5x3 cm nodosity was observed located in the upper midline of the chest. Firm consistency, moveable, painless and with no increase in local temperature. The axillary lymph nodes were not palpable bilaterally, there were no engorged veins and no ripples in the skin of the chest wall.

2.2 Diagnostic Assessment

A Fine Needle Aspiration Cytology (FNAC) was done which suggested a round cell neoplasm.

2.3 Intervention

An excisional biopsy of the nodosity was performed under general anesthesia.(Fig. 1a) A mass of 5x4x2 cm was removed after separating from surrounding structures and sent for histopathology (Fig. 1b).

2.4 Histopathological Findings

Histopathologically, the hematoxylin and eosin (HE) stained sections showed a tumor composed of an epithelial component exhibiting the typical population of basaloid and ghost cells and a mesenchymal component showing fibroblastic cells proliferation. The basaloid were characterized by round to oval, hyperchromatic nuclei and scanty cytoplasm. The ghost cells were eosinophilic with a central unstained shadow in the site of the lost nucleus suggestive of calcified and ossified adnexal tumour favouring pilomatrixoma (Fig. 2).

2.5 Follow-up and Outcomes

The patient tolerated the wide excision well and continued to keep regular follow-up appointments with surgery staff.

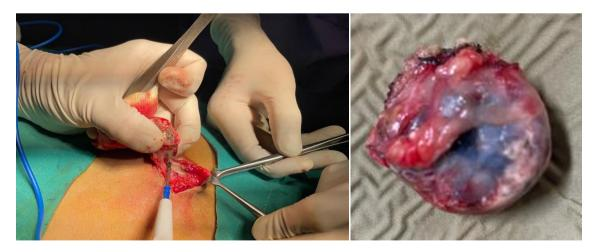

Fig. 1a. Intraoperative excisional biopsy; 1b. The excised mass

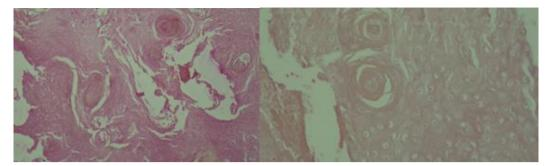

Fig. 2. H/E stain showing ghost cells

3. DISCUSSION

Pilomatrixoma, also known as calcifying epithelioma of Malherbe, develops from the matrix cells of hair follicles. This lesion, formerly assumed to originate in the sebaceous glands, was first reported by Malherbe and Chenantais in 1880 and given the name calcifying epithelioma. To more clearly communicate the histological origin, Forbis and Helwig (1961) coined the term pilomatrixoma in their paper [1,2].

About 90 occurrences of a rare malignant variant called pilomatrix carcinoma have been recorded in the medical literature. It can recur and has an aggressive local pattern. It has shown evidence of metastasis in numerous instances. The hallmarks of malignancy, such as a high mitotic rate with atypical mitoses, central necrosis, infiltration of skin and soft tissue, or invasion of blood and lymphatic vessels [1-4]. We did not find any such malignant features in our case.

In most cases, the skin directly over a tumor will seem and feel normal, but the examiner may notice a tent sign – a flattening of part or all of the tumor's surface with angulation that resembles the side of a tent – if they stretch the skin. This is because the tumor is fusing with the epidermis above it, which causes blood vessels to develop through the skin and cause a bluish or reddish tint [9]. Myotonic dystrophy, Gardner syndrome, xeroderma pigmentosum, and basal cell nevus syndrome have all been linked to multiple pilomatrixomas, despite the fact that these tumors are typically isolated [3,6,8].

A pilomatrixoma is characterized by distinct tumor borders and a connective tissue capsule on histopathology. It can be found in the dermal or subcutaneous tissue. Cystic transformation is common, and the tumor itself consists of islands of epithelial cells formed of varied numbers of uniform basaloid matrical cells. These basaloid cells centrally degenerate as the tumor advances in stage. The unstained centers of these cells give rise to the awkward appearance of ghost or shadow cells. Despite their specificity, however, these phantom cells are not restricted to pilomatrixomas. There could be a moderate to severe inflammatory response. Giant cells not native to the body, keratin fragments, and central calcifications are also present. In between 70% and 85% of instances, calcification was observed [2,7,10-12].

Due to their often superficial, tiny, and wellcircumscribed nature, pilomatrixomas are rarely evaluated with diagnostic imaging. In this example, plain radiographs showed nothing unusual, however pilomatrixomas often show calcification at certain points. CT scans reveal a well-defined, subcutaneous lesion of dense soft tissue, with or without calcification. On MRI, calcifications could look like a rim-enhancing lesion with some small pockets of signal dropout [13-15]. A well-defined mass is seen on ultrasound. either totally echogenic with prominent posterior or acoustic shadowing in the subcutaneous laver or with inner echogenic foci and a peripheral hypoechoic rim [16].

Reviewing several case reports and series, Wang et al. found that 45 percent of pilomatrixoma patients were misdiagnosed by fine needle aspiration cytology [17]. However, fine needle aspiration has been found to be quite accurate in their study and other more recent studies when two critical components are observed, basaloid cells and ghost cells, since this has been found to be specific for pilomatrixoma [10].

Marginal excision, like in this case, is a common method of treating pilomatrixomas. Excision of the skin may be necessary if the tumor has invaded the dermis. The recurrence rate is quite small, falling between 3% and 0% [1,2,4,7]. Recurrence or rapid growth after surgical excision warrants reapproach to rule out malignancy or misdiagnosis.

4. CONCLUSION

The purpose of present case report was to raise awareness among clinicians regarding varied locations of pilomatrixoma and illustrate the value of careful clinical screening, which can render definitive diagnosis of early, asymptomatic and clinically unsuspected cases of pilomatrixoma.In such cases wide excision surgery is recommended.

ETHICAL APPROVAL

As per international standard or university standards written ethical approval has been collected and preserved by the author(s).

CONSENT

As per international standards or university standards, patient(s) written consent has been collected and preserved by the author(s).

COMPETING INTERESTS

Authors have declared that no competing interests exist.

REFERENCES

- Birman MV, Mc Hugh JB, Hayden RJ, Jebson PJL. (n.d.). Pllom Atr IxomA of the fore Arm: A cAse re Port. Nih.gov. Retrieved August 10, 2023. Available:https://www.ncbi.nlm.nih.gov/pm c/articles/PMC2723706/pdf/iowa0029-0121.pdf
- 2. Moehlenbeck FW. Pilomatrixoma (calcifying epithelioma): A statistical study. Archives of Dermatology. 1973 Oct 1;108(4):532-4.
- Harper PS. Calcifying epithelioma of Malherbe: Association with myotonic muscular dystrophy. Archives of Dermatology. 1972 Jul 1;106(1):41-4.
- Noguchi H, Kayashima K, Nishiyama S, Ono T. Two cases of pilomatrixoma in Turner's syndrome. Dermatology. 1999 Dec 24;199(4):338-40.

- Malherbe A, Chenantais J. Note sur1' pithomecalcifi des glandes sabacees. Prog Med (Paris).
- 6. Forbis R, Helwig EB. Pilomatrixoma. Arch Dermatol. 1961;83:606-618.
- Lopansri S, Mihm MC., Jr Pilomatrix carcinoma or calcifying epitheliocarcinoma of Malherbe: A case report and review of literature. Cancer. 1980 May 1;45(9):2368– 73. [PubMed]
- Kumaran N, Azmy A, Carachi R, Raine PA, Macfarlane JH, Howatson AG. Pilomatrixoma - accuracy of clinical diagnosis. J Pediatr Surg. 2006;41:1755-1758.
- 9. Graham JL, Merwin CF. The tent sign of pilomatricoma. Cutis. 1978;22:577–80.
- 10. Solanki P, Ramzy I, Durr N, Henkes D. Pilomatrixoma: Cytologic features with differential diagnostic considerations. Arch Pathol Lab Med. 1987;I(11):294–297.
- Pant I, Joshi SC, Kaur G, Kumar G. Pilomatricoma as a diagnostic pitfall in clinical practice: report of two cases and review of literature. Indian J Dermatol. 2010 Oct;55(4):390-2
- DeRosa DC, Lin-Hurtubise K. Pilomatricoma: an unusual dermatologic neoplasm. Hawaii J Med Public Health. 2012 Oct;71(10):282-6
- Som PM, Shugar JM, Silvers AR. CT of pilomatrixoma in the cheek. Am J Neuroradiol. 1998;19:1219–1220.
- De Beuckeleer LH, De Schepper AM, Neetens I. Magnetic resonance imaging of pilomatricoma. Eur Radiol. 1996;6:72–75
- Hoffmann V, Roeren T, Möller P, Heuschen G. MR imaging of a pilomatrixoma. Pediatr Radiol. 1998;28: 272.
- 16. Hughes J, Lam A, Rogers M. Use of ultrasonography in the diagnosis of childhood pilomatrixoma. Pediatr Dermatol. 1999;16:341–344.
- Wang J, Cobb CJ, Martin SE, Venegas R, Wu N, Greaves TS. Pilomatrixoma: clinicopathologic study of 51 cases with emphasis on cytologic features. Diagn Cytopathol. 2002;27:167–172.

© 2023 Bhole and Bhole; This is an Open Access article distributed under the terms of the Creative Commons Attribution License (http://creativecommons.org/licenses/by/4.0), which permits unrestricted use, distribution, and reproduction in any medium, provided the original work is properly cited.

Peer-review history: The peer review history for this paper can be accessed here: https://www.sdiarticle5.com/review-history/108015