DOI: 10.7860/JCDR/2022/52367.15947

Dentistry Section

# A Serviceable Treatment Option for Partially Edentulous Cases- From Traditional to Technological

MALIKA JAGANNATH SEHGAL<sup>1</sup>, SUREKHA ANIL DUBEY<sup>2</sup>



## **ABSTRACT**

Rehabilitating patients with partial edentulism always pose countless challenges to the clinicians. Despite of the popularity of fixed options, many individuals opt for removable prosthesis as an alternative due to monetary constraints, local anatomic factors and several medical conditions contradicting the use of fixed prosthesis. This case report describes the oral rehabilitation of two patients exhibiting Kennedy's class 1 and class 2 conditions, respectively. In the first case, the patient was already a cast partial denture wearer and reported to the Department of Prosthodontics for the replacement of the same due to broken mandibular partial denture. However, in the second case, the patient sought replacement of the missing mandibular teeth in the form of a removable partial denture. In both the cases, the cast partial dentures were fabricated using Computer Aided Designing and Computer Aided Manufacturing (CAD-CAM). The patients have shown enhancement in the fit of the prosthesis and at the same time shriveled the human handling faults, indistinctness, and surplus time period as well as the cost.

Keywords: Cast partial denture, Partially edentulous mandibular arch, Removable partial denture, Telescopic crown

# **CASE REPORT**

## Case 1

A 73-year-old female patient reported to the Department of Prosthodontics with the chief complaint of difficulty in mastication owing to broken mandibular cast partial denture since five months [Table/Fig-1]. The medical history of the patient was not significant. Meanwhile, the past dental history disclosed that the patient was a partial denture wearer with both upper and lower arches since five years.

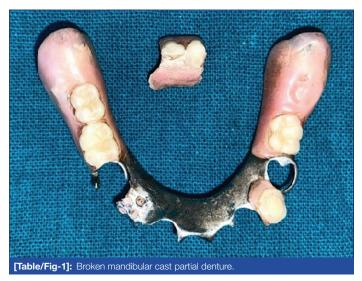

A thorough intraoral examination was carried out which revealed multiple missing teeth number-15, 16, 17, 25, 26, 27, 33, 35, 36, 37, 43, 45, 46, 47 in both maxillary and mandibular arches. Radiographic investigation included orthopantomogram which confirmed generalised horizontal bone loss and the endodontically treated mandibular right first premolar [Table/Fig-2]. After explaining all the findings and discussing the possible management options with the patient, such as acrylic partial dentures, cast partial dentures and implant supported prosthesis, a comprehensive treatment plan was formulated, which included the root canal therapy with the mandibular left bicuspid followed by the telescopic crown on

the former and the already endodontically treated mandibular right first premolar.

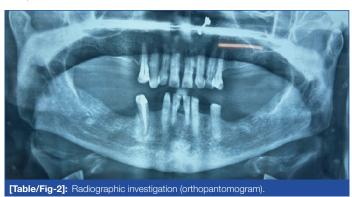

After finishing the endodontic phase of the mandibular left premolar, diagnostic impressions were made and the surveying of the cast was accomplished followed by designing of the partial denture. Considering that the patient manifested with the broken prosthesis and Kennedy's class 1 condition (bilateral distal extension), it was decided to place telescopic crowns on the mandibular right and left biscuspids and a linguoplate major connector which also performed the function of an indirect retainer. After surveying, mouth preparation was carried out which included tooth preparation with 34 and 44 followed by the cementation of the copings and making of a fresh impression [Table/Fig-3].

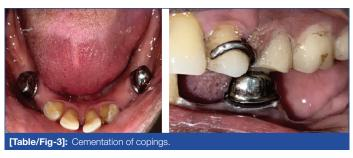

The cast thus obtained from this impression was scanned and the cobalt chromium framework was fabricated using the CAD-CAM technology [Table/Fig-4].

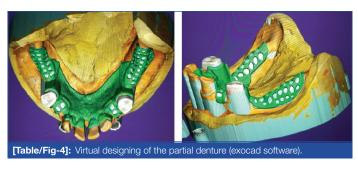

Next, the framework was tried on in the patient [Table/Fig-5] and after considering its fit to be appropriate a compact self-cured acrylic resin tray was added at its free saddle end. The flanges of the tray were made to extend adequately to an all inclusive functional depth of the sulcus and the retromolar area [Table/Fig-6].

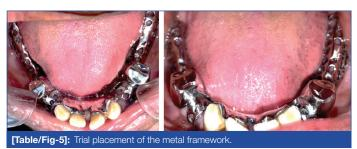

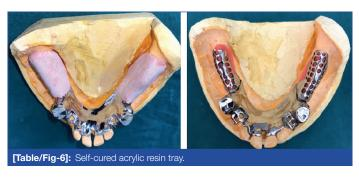

Border molding was carried out using low fusing impression material followed by the final impression which was made with the rubber based impression material [Table/Fig-7]. Subsequently, modification of the cast was carried out in a laboratory.

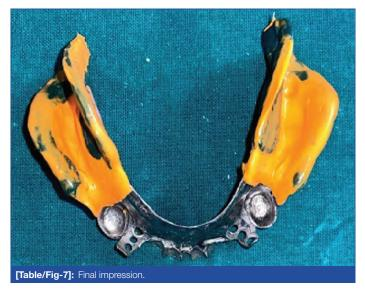

Two saw cuts were made distal to the both the bicuspids on each side followed by an additional nick which was made parallel along the medial area of the edentulous ridge, outspreading from the utmost posterior part of the cast to the most medial position of the principal cut [Table/Fig-8].

To assist in retention of the freshly dispensed stone, the grooves were positioned on the medial aspect of the cast stone. Beading

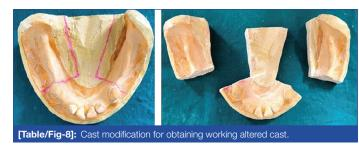

and boxing of the final impression material was accomplished which was later poured in die stone [Table/Fig-9]. After obtaining the working altered cast the framework was again seated on the altered cast and wax rims were fabricated over it [Table/Fig-10a,b].

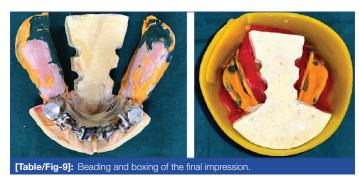

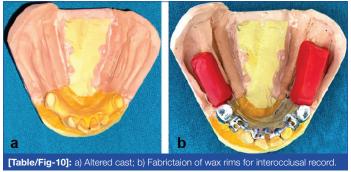

Since, the left over opposing teeth did not show a distinct intercuspal location, they were trimmed off and the wax rims were made on the upper framework as well. Then interocclusal records were made and were mounted in an appropriate relation.

Consequently, wax try-in was executed followed by processing and finishing of the partial dentures [Table/Fig-11,12]. Position of the jaw and occlusion were substantiated at the time of delivery. Thorough denture maintenance directives were conveyed to the patient [Table/Fig-13a-c]. The patient was recalled after a period of one week and the necessary adjustments were carried out followed by the recall

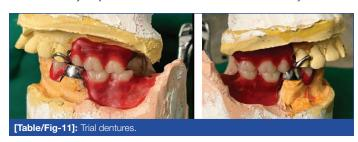

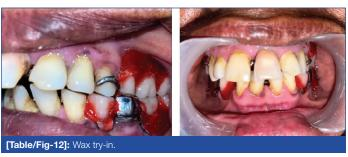

periods of one month, three months and one year. At the end of one year follow-up period, the patient reported with the improved masticatory function.

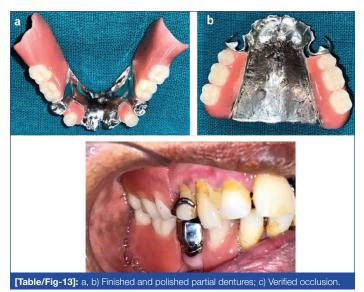

## Case 2

A 48-year-old female patient reported to the Department with the presenting complaint of difficulty in mastication as a result of missing teeth in lower right and left back region of jaw since one year. The medical history of the patient revealed that she had hypothyroidism since two years and was on the medications for the same. Also, patient was a betel nut chewer for past 10 years but claimed to have stopped the habit. The past dental history disclosed that the patient underwent root canal therapy in the lower right back region of jaw one year back along with the extraction of the carious teeth on the contralateral side of the same arch. A thorough intraoral examination unveiled multiple missing teeth in the mandibular arch, carious mandibular right second molar and silver filling with the mandibular left second premolar and second molar and maxillary right first molar.

Radiographic investigation in the form of orthopantomogram was carried out, which revealed proximal caries with right mandibular second molar, periapical radiolucency with left mandibular second premolar and fractured endodontically treated second molar. Endodontic therapy along with a dislodged prosthesis was also observed with right maxillary first molar [Table/Fig-14].

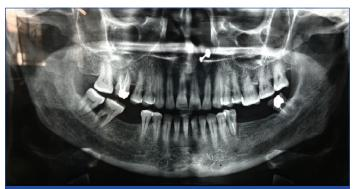

[Table/Fig-14]: Radiographic investigation (orthopantomogram).

After elucidating all the outcomes and discussing the promising management alternatives with the patient such as acrylic partial dentures, cast partial dentures, tooth supported fixed dental prosthesis with 45, 46 and 47 region and implant supported prosthesis in the 36, 37 region, an all-inclusive treatment strategy was framed, which comprised of the root canal therapy with the right mandibular first molar followed by extraction with left mandibular second bicuspid and molar and prosthesis placement with right maxillary first molar. Once the root canal therapy of the salvageable tooth and the extraction of the non salvageable teeth

were completed, the healing of the sites was allowed to take place. Subsequently diagnostic impressions were made and surveying of the mandibular cast was carried out [Table/Fig-15].

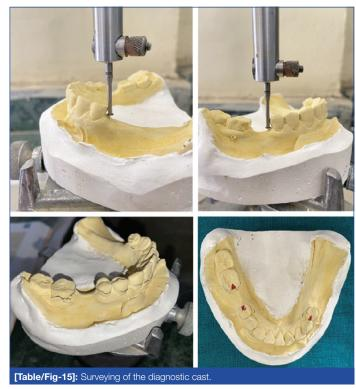

The surveying procedure revealed the need to carry out the mouth preparation which involved those course of action that will return the mouth to optimim health and would eliminate any condition that can be detrimental to the success of removable partial denture. The mouth prepration here can be divided into:

- The prepration of the proximal tooth surfaces of the mandibular right and left biscuspids to deliver guiding planes as well as reduction of the unwarranted tooth contours to eradicate the interferences and permit a more satisfactory position of reciprocal and retentive clasp arm.
- Reduction of the right mandibular first molar for crown placement.
- 3. Preparation of occlusal rest seat on mandibular abutment teeth. For right mandibular first molar, the tooth was prepared such that sufficient clearance was provided for the rest within the preparation [Table/Fig-16].

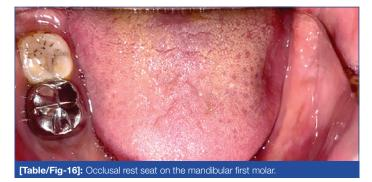

Next the crown with the provision for rest seat was cemented on the right mandibular first molar followed by impression making using McLeans physiologic method [1, 2], wherein a custom tray was constructed on the diagnostic cast and a functional impression was made. Border moulding was carried out with low fusing impression material followed by the final impression which was made with the rubber based impression material. Then, a hydrocolloid over impression was made while retaining the functional impression in its anticipated position [Table/Fig-17].

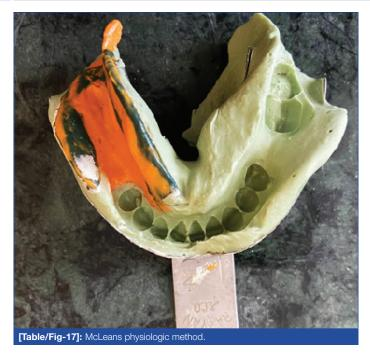

The cast consequently acquired from this impression was scanned and the cobalt chromium framework was fabricated using the CAD-CAM technology. Subsequently, the framework was tried on in the patient and after bearing in mind its fit to be appropriate then at that point a bite was recorded for the arrangement of artificial teeth [Table/Fig-18].

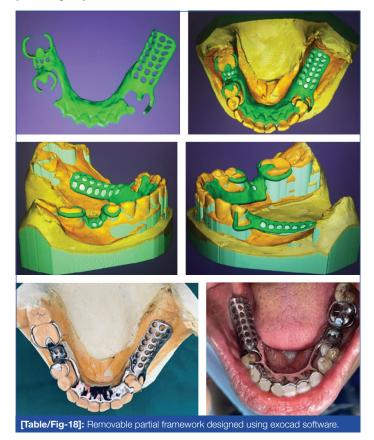

Afterwards, wax try-in was accomplished followed by the necessary modifications [Table/Fig-19]. The partial dentures were then processed and finished. At the time of delivery, the jaw position and occlusion were substantiated. In depth denture maintenance directives were delivered to the patient which include instructions regarding the hygiene maintenance and insertion and removal directions [Table/Fig-20]. The patient was then recalled after a period of 1 week and all the necessary adjustments were carried followed by consequent recall periods of one month, three months and one year. Patient reported with improved masticatory efficiency at each appointment.

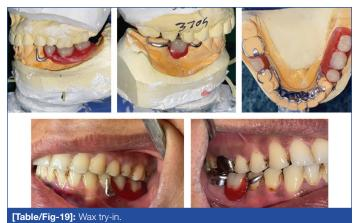

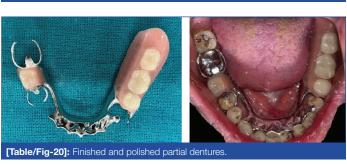

## DISCUSSION

period of time [6].

The objective of the current case series is to exemplify a methodology that is a combination of both orthodox as well as digital workflow for construction of the removable partial denture. Since, the suitable design of the cast metal framework plays a crucial protagonist in long-term accomplishment and efficient use of a prosthesis [3].

Telescopic crowns incorporated into the cast partial denture proved to be a better management preference in the first case report which depicted bilateral distal extension scenario. Here, the movement of the bases is restricted by the use of inflexible retainers accompanied by cylinder-shaped or conical primary copings in addition to accurate fit of the former with the subordinate restoration. The tapered conformation of the communicating walls produces a compressive intersurface tension. One of the principal assistance of the telescopic retainers is the conduction of the forces in the favourable direction [4].

It has been very well-documented in the literature that the abutments harbouring telescopic retainers are known to exhibit reduction in the lateral stresses. The additional benefits include:

- 1. Failure of the abutment tooth- the prosthesis can be effortlessly restored by means of acrylic resin by constructing the secondary crown all over again into a pontic.
- Effective household maintenance-removal of the overprosthesis subsequently leads to copings that can be certainly cleaned owing to the decent ease of access around their gingival margins once the overprostheis is detached.

Protection of the abutment teeth against carious lesions [5-8].

However, the success of such type of prosthesis is governed by the proficiency of the clinician and the skillfulness of the technician since establishing the occlusion not only enhances the masticatory abilities but is also closely related to the muscles of mastication [9]. Even though a frequently ignored procedure, the practise of telescopic crowns for removable dental prosthesis has not been fully exploited regardless of it being an admirable management alternative as it enables superior hygiene maintenance by the patient and/or dental

Also, the altered cast impression technique utilised in the first scenario is most commonly employed in the mandibular distal extension cases. It was first described by Applegate. It aids

specialist and aids to preserve debateable teeth for an extended

fulfilling the necessities of linking the anatomic form of the teeth to the functional form of the residual ridge [2]. Leupold RJ and Kratochvil FJ and Holmes JB in their articles regarding the altered cast impression technique have mentioned that utilising the former technique results in minimum movement of the base at the time of placement and displays the most favourable ridge to denture base relationship [10,11].

The use of Kratochvil's system: mesial rest, proximal plate, and I-bar has been utilised in the Kennedy's class II modification 1 scenario of second case report. The I-bar scheme encounters all of the necessities of a partial denture clasp system: vertical support, horizontal stabilisation, retention, reciprocation, and passivity. Successful use of the I-bar system necessitates cautious exploration and outlining of every component, proficient abutment preparation, and accurate fitting of the partial denture framework [1].

It is possible to design and construct a partial denture using CAD/CAM. CAD software permits uninterrupted control of segments of discrete components of the prosthesis, and hereafter, regulates the execution of strategic mechanical factors, and at the same time designing of marginally noticeable attaching components. Therefore, by means of CAM, it is possible to exactly fabricate the entire prosthesis with a precision of up to 0.1 mm [12].

# **CONCLUSION(S)**

Restoring a partially edentulous mouth has always been a challenge for most of the clinicians. Cast partial dentures are one of the most viable treatment options available for the patients with few missing teeth in whom the fixed or implant supported prosthesis are contraindicated whether due to underlying medical disorders or the local condition of the oral cavity. Therefore, proper treatment

planning is an integral part of rehabilitating such patients, keeping in mind their aesthetic and functional needs.

# **REFERENCES**

- [1] Phoenix RD, Cagna DR, Charles F. Stewart's clinical removable partial prosthodontics. Quintessence Publishing Co Inc. 2008;4th Ed:355-56. ISBN-10: 0-86715-485-3 / ISBN-13: 978-0-86715-485-6.
- [2] Carr A, Brown DT. McCracken's Removable Partial Prosthodontics. 2015; 13th Edition: 231-34. ISBN: 9780323339919.
- [3] Nimonkar S, Belkhode VM, Sathe S, Borle A. Prosthetic rehabilitation for hemimaxillectomy. J Datta Meghe Inst Med Sci Univ. 2019;14:99-102.
- [4] Gupta SH, Viswambaran M, Vijayakumar R. Telescopic retainers for removable partial dentures. Med J Armed Forces India. 2015;71(Suppl 2):S578-80. Available from: https://www.ncbi.nlm.nih.gov/pmc/articles/PMC4705287/.
- [5] Pezzoli M, Rossetto M, Calderale PM. Evaluation of load transmission of distalextension removal partial dentures using reflection photoelasticity. J Prosthet Dent. 1986;56:325-27.
- [6] Minagi S, Natsuaki N, Nishigawa G, Sato T. New telescopic crown design for removable partial dentures. J Prosthet Dent. 1999;81:684-88.
- [7] Wenz HJ, Hertrampf K, Lehmann KM. Clinical longevity of removable partial dentures retained by telescopic crowns: Outcome of the double crown with clearance fit. Int J Prosthodont. 2001;14:207-13.
- [8] Widbom T, Lofquist L, Widbom C, Soderfeldt B, Kronstrom M. Tooth-supported telescopic crown-retained dentures: An up to 9-year retrospective clinical followup study. Int J Prosthodont. 2004;17:29-34.
- [9] Bhoyar PS, Godbole SR, Thombare RU, Pakhan AJ. Effect of complete edentulism on masseter muscle thickness and changes after complete denture rehabilitation: An ultrasonographic study: Complete edentulism and masseter muscle. J Investig Clin Dent. 2012;3(1):45-50. Available from: https://onlinelibrary. wiley.com/doi/10.1111/i.2041-1626.2011.0088.x.
- [10] Leupold RJ, Kratochvil FJ. An altered-cast procedure to improve tissue support for removable partial dentures. J Prosthet Dent. 1965;15(4):672-78. Available from: https://www.sciencedirect.com/science/article/pii/0022391365900387.
- [11] Holmes JB. Influence of impression procedures and occlusal loading on partial denture movement. J Prosthet Dent. 1965;15:474-83.
- [12] Malara P, Dobrzański LB, Dobrzańska J. Computer-aided designing and manufacturing of partial removable dentures. J Achiev Mater Manuf Eng. 2015;73(2):08.

#### PARTICULARS OF CONTRIBUTORS:

- 1. Postgraduate Student, Department of Prosthodontics, Sharad Pawar Dental College and Hospital, Nagpur, Maharashtra, India.
- 2. Professor, Department of Prosthodontics, Sharad Pawar Dental College and Hospital, Wardha, Maharashtra, India.

## NAME, ADDRESS, E-MAIL ID OF THE CORRESPONDING AUTHOR:

Malika Jagannath Sehgal,

Postgraduate Student, Department of Prosthodontics, Sharad Pawar Dental College and Hospital, Maharashtra, India.

E-mail: malikasehgal123@gmail.com

## AUTHOR DECLARATION:

- Financial or Other Competing Interests: None
- Was informed consent obtained from the subjects involved in the study? Yes
- For any images presented appropriate consent has been obtained from the subjects. Yes

## PLAGIARISM CHECKING METHODS: [Jain H et al.]

- Plagiarism X-checker: Sep 13, 2021
- Manual Googling: Oct 30, 2021
- iThenticate Software: Jan 11, 2022 (9%)

ETYMOLOGY: Author Origin

Date of Submission: Sep 12, 2021 Date of Peer Review: Oct 30, 2021

Date of Peer Review: Oct 30, 2021
Date of Acceptance: Nov 15, 2021
Date of Publishing: Feb 01, 2022